Q1 Did you find case 779 difficult in round I

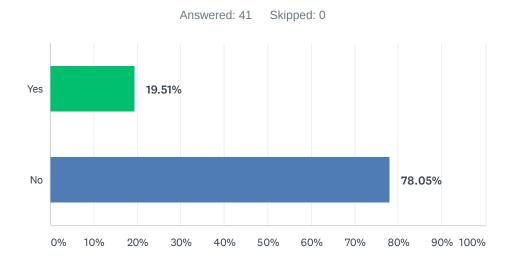

ANSWER CHOICES	RESPONSES	
Yes (1)	19.51%	8
No (2)	78.05%	32
TOTAL		41

BASIC STATISTICS				
Minimum	Maximum	Median	Mean	Standard Deviation 0.40
1.00	2.00	2.00	1.80	

#	ANY OTHER COMMENTS	DATE
1	Hardly ever exposed to these.	2/5/2020 10:30 AM
2	Probably just because the immunohistochemistry findings were provided. If not provided maybe a bit more tricky	1/16/2020 12:05 PM
3	Don't remember it	1/15/2020 3:40 PM

Q2 Do you see EBUS cases / clots in your department?

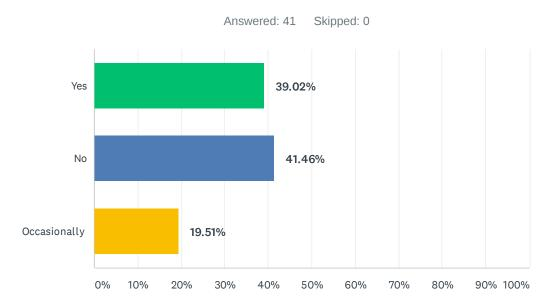

ANSWER CHOICES	RESPONSES	
Yes (1)	39.02%	16
No (2)	41.46%	17
Occasionally (3)	19.51%	8
TOTAL		41

BASIC STATISTICS				
Minimum	Maximum	Median	Mean	Standard Deviation
1.00	3.00	2.00	1.80	0.74

#	ANY OTHER COMMENTS	DATE
1	The department gets them, but I rarely report them personally.	1/20/2020 2:48 PM
2	This is started very recently	1/15/2020 4:38 PM
3	Seen by cytopathologist	1/15/2020 1:56 PM

Q3 Would you be happy for these type of cases to be included as test cases?

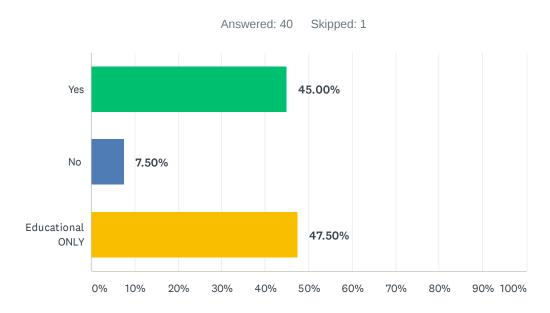

ANSWER CHOICES			RESPONSES	3	
Yes (1)			45.00%		18
No (2)			7.50%		3
Educational ONLY (3)			47.50%		19
TOTAL					40
BASIC STATISTICS					
Minimum 1.00	Maximum 3.00	Median 2.00	Mean 2.03	Standard Deviation 0.96	

#	ANY OTHER COMMENTS	DATE
1	Initially at least, until range of appearances become more familiar to those not routinely seeing EBUS.	1/17/2020 7:05 AM

Q4 Any other comments you wish to communicate?

Answered: 13 Skipped: 28

#	RESPONSES	DATE
1	No, thanks.	2/5/2020 5:22 PM
2	This is a specialised area and I feel it is unfair to include it in the general EQA	2/5/2020 3:53 PM
3	Usually scanty lesional areas in EBUS cores and IHC is required for difficult / rare diagnoses. Its a task to deal with these type of cases in our routing practice itself forget about the EQAs doing under the present times of pressures.	2/5/2020 11:31 AM
4	Too specialist in my opinion.	2/5/2020 10:30 AM
5	no	2/5/2020 9:55 AM
6	No	2/5/2020 9:51 AM
7	No	1/29/2020 10:36 AM
8	•	1/16/2020 3:26 PM
9	we have only recently started reporting these cases but I see no particular problem with including them in the EQA.	1/15/2020 7:11 PM
10	how about digital only cases for things like respiratory where only small biopsies seen by most people outside of thoracic centres.	1/15/2020 6:47 PM
11	Only a few people do these so not appropriate for a general eqa. In addition usually part of a cytology always assessment and not really histology.	1/15/2020 3:40 PM
12	No	1/15/2020 2:27 PM
13	This is cytology and not histology.	1/15/2020 1:50 PM